









Wednesday, August 10, 11

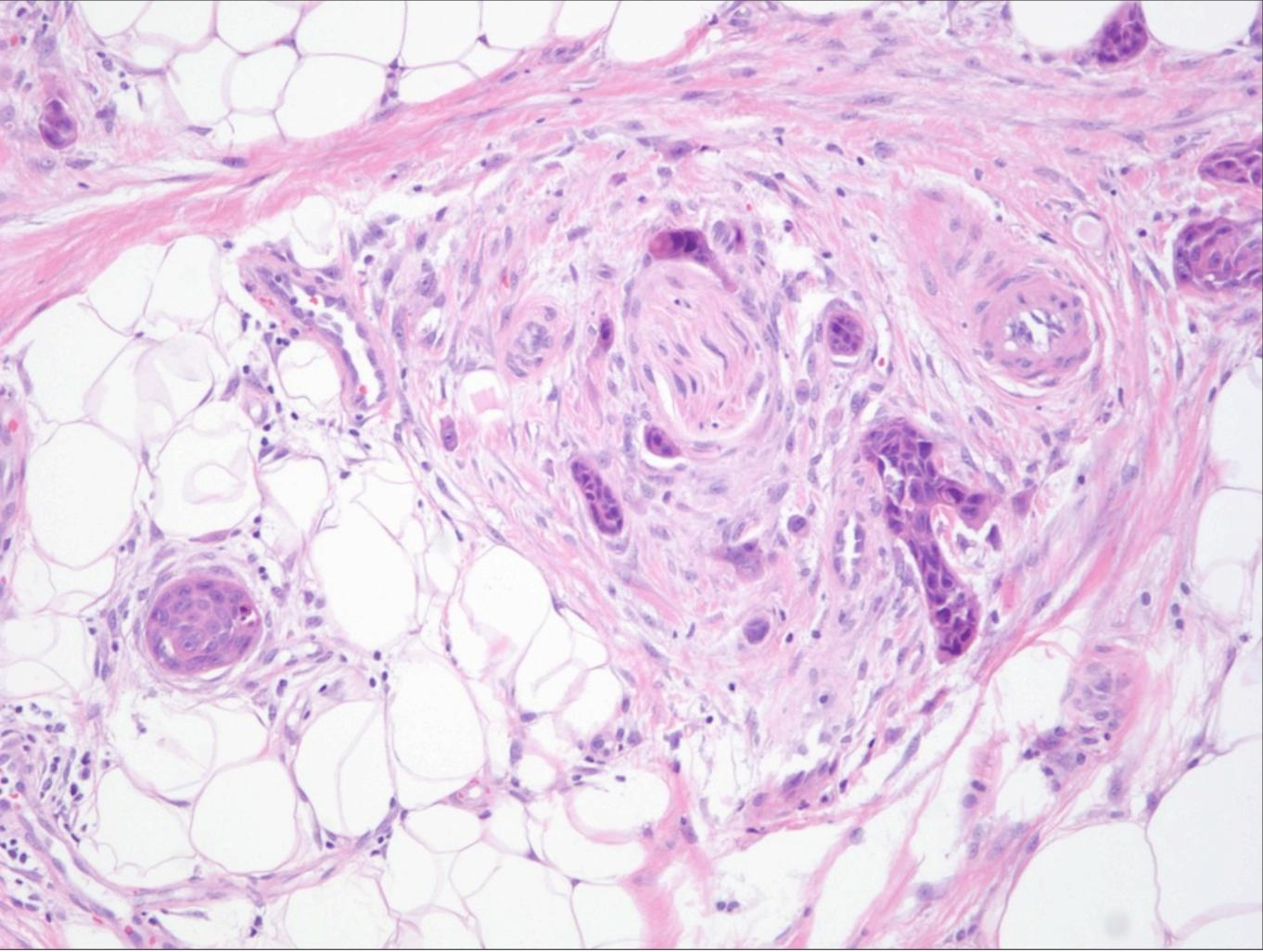

Wednesday, August 10, 11

Invasive Squamous Cell Carcinoma, Poorly Differentiated With Vascular and Perineural Invasion

Perineural Invasion

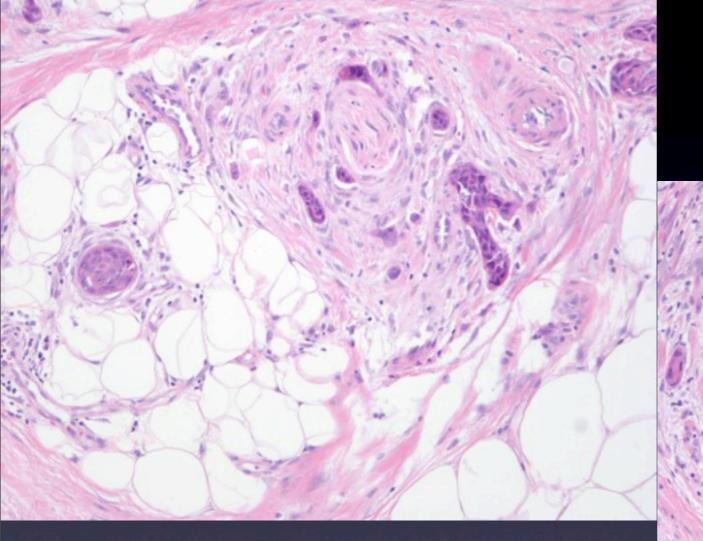





Vascular Invasion

Wednesday, August 10, 11